EXHIBIT C

3/12/12 Head CT Findings

3/12/12 Head CT Findings

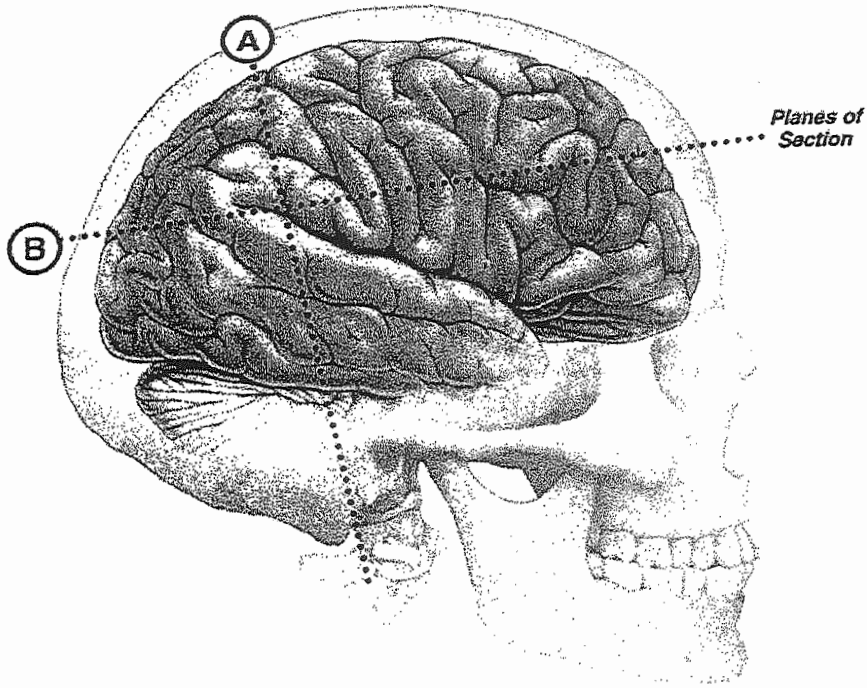

Axial View of Head

Diffuse cerebral edema with loss of sulci and compression of ventricular system

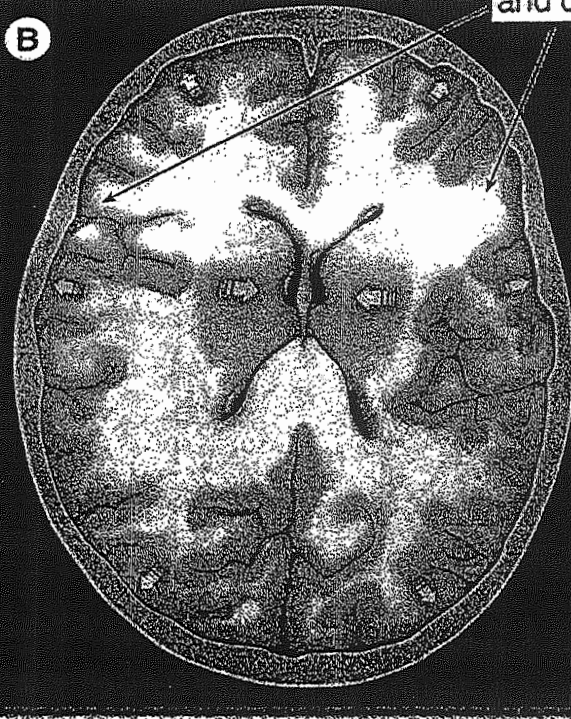

3/12/12 Axial CT
Im: 19/33



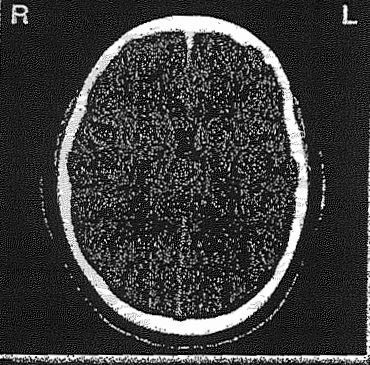

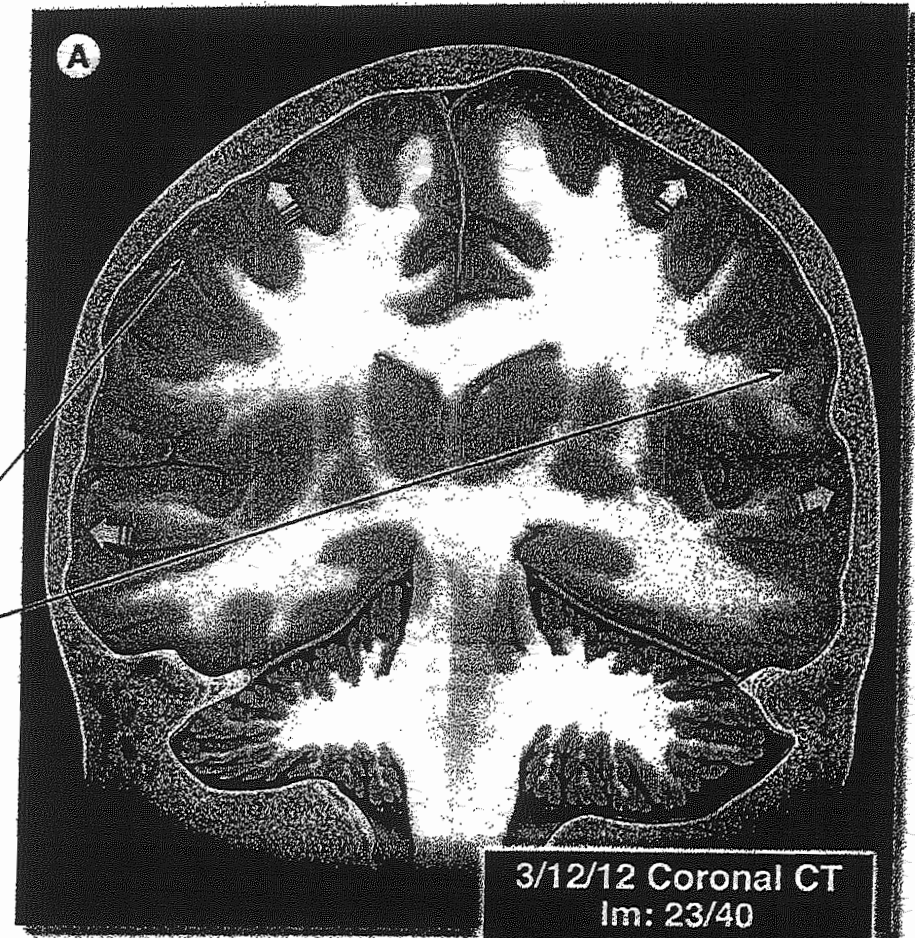

Coronal View of Head

3/12/12 Coronal CT
Im: 23/40



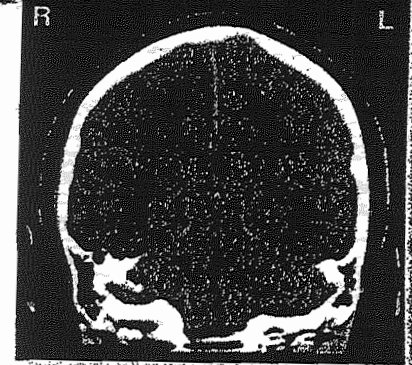

EXHIBIT

"C"